



Supporting Information

Supplementary image

**This appendix was part of the submitted manuscript and has been peer reviewed.
It is posted as supplied by the authors.**

Appendix to: Holmes TR, Hepschke JL, Jacobson I, Maloof A. Mucormycosis: early treatment is the key to survival. *Med J Aust* 2021; doi: 10.5694/mja2.51290.

Appendix

Contrast-enhanced T1-weighted axial MRI showing progression of disease



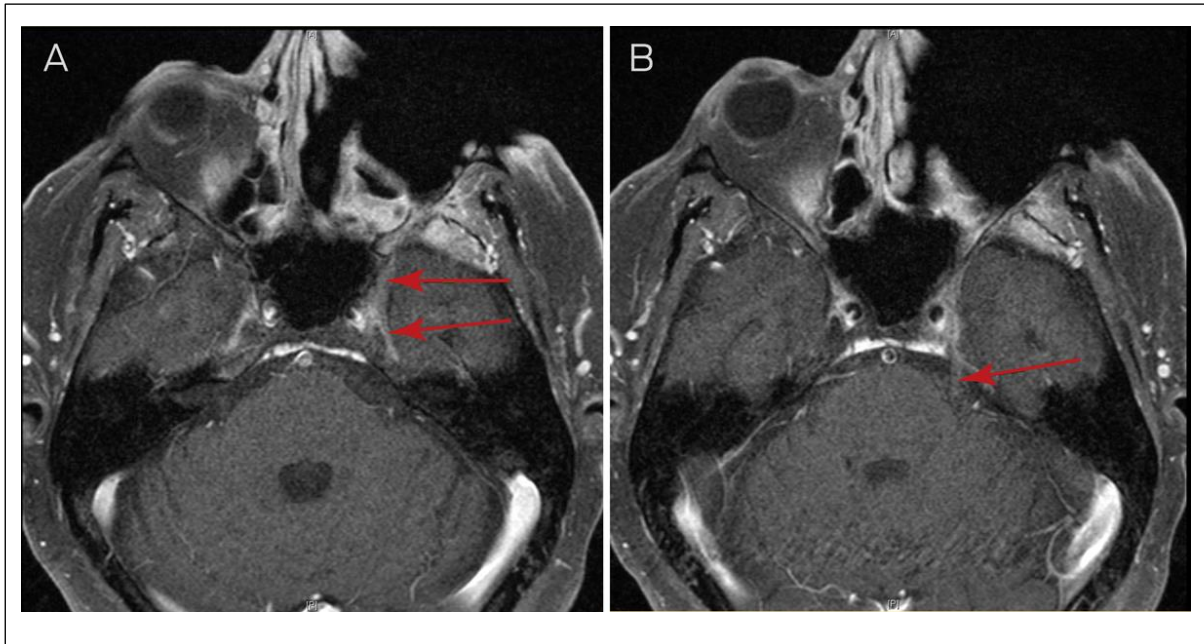

A: Enhancement within the left infratemporal fossa, asymmetry of the cavernous sinus, and overlying dural enhancement (arrows).

B: Enhancement of the trigeminal nerve (arrow).